

グリオキサルのマウスを用いた経口投与による
がん原性試験（混水試験）報告書

試験番号：0268

PHOTOGRAPHS

PHOTOGRAPHS

- PHOTOGRAPH 1 KIDNEY :
 NECROSIS : PAPILLA (arrow A)
 DESQUAMATION : PELVIS (arrow B)
 MALE, 3000ppm, ANIMAL No. 1345 (H&E)
- PHOTOGRAPH 2 KIDNEY : DESQUAMATION : PELVIS (arrow)
 MALE, 3000ppm, ANIMAL No. 1303 (H&E)
- PHOTOGRAPH 3 KIDNEY : BASOPHYLIC CHANGE (arrow)
 MALE, 3000ppm, ANIMAL No. 1303 (H&E)
- PHOTOGRAPH 4 LIVER : GRANULATION (arrow)
 MALE, 3000ppm, ANIMAL No. 1304 (H&E)
- PHOTOGRAPH 5 NASAL CAVITY :
 EOSINOPHYLIC CHANGE : RESPIRATORY EPITHELIUM
 FEMALE, 6000ppm, ANIMAL No. 2316 (H&E)
- PHOTOGRAPH 6 NASAL CAVITY :
 EOSINOPHYLIC CHANGE : OLFACTORY EPITHELIUM
 MALE, 3000ppm, ANIMAL No. 1304 (H&E)
- PHOTOGRAPH 7 NASAL CAVITY :
 RESPIRATORY METAPLASIA : OLFACTORY EPITHELIUM
 MALE, 3000ppm, ANIMAL No. 1319 (H&E)
- PHOTOGRAPH 8 NASAL CAVITY :
 RESPIRATORY METAPLASIA : GLAND (arrow)
 FEMALE, 6000ppm, ANIMAL No. 2327 (H&E)



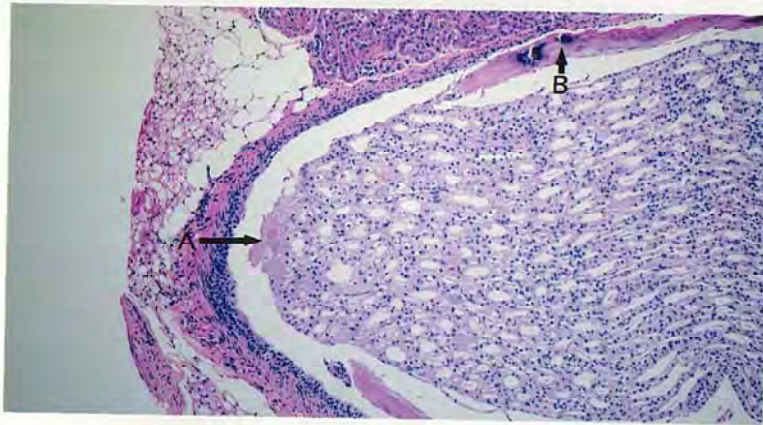

PHOTOGRAPH. 1



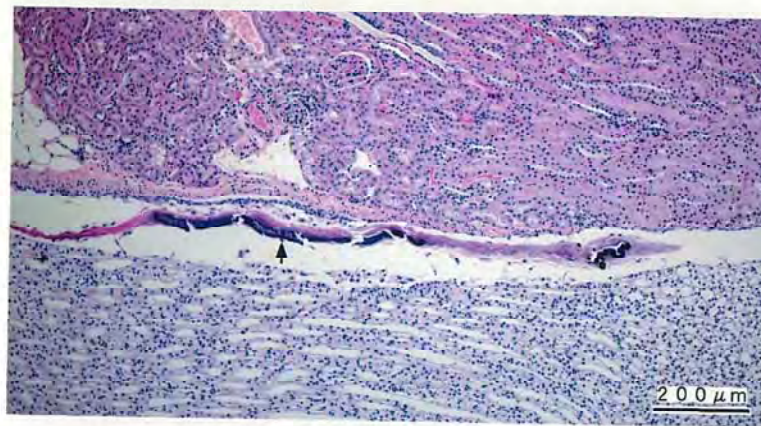

PHOTOGRAPH. 2



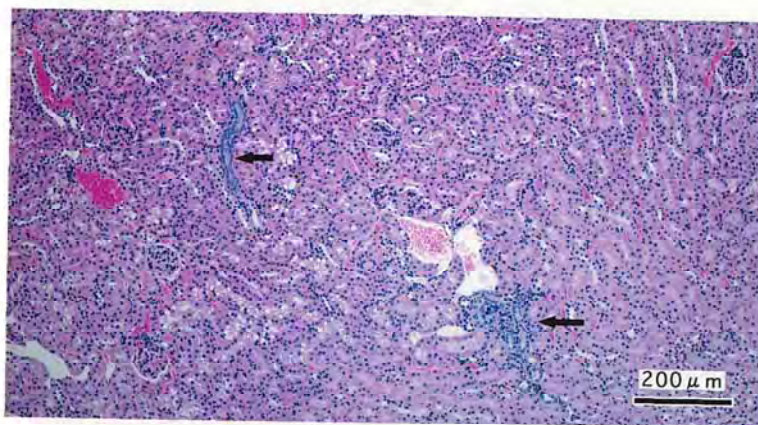

PHOTOGRAPH. 3



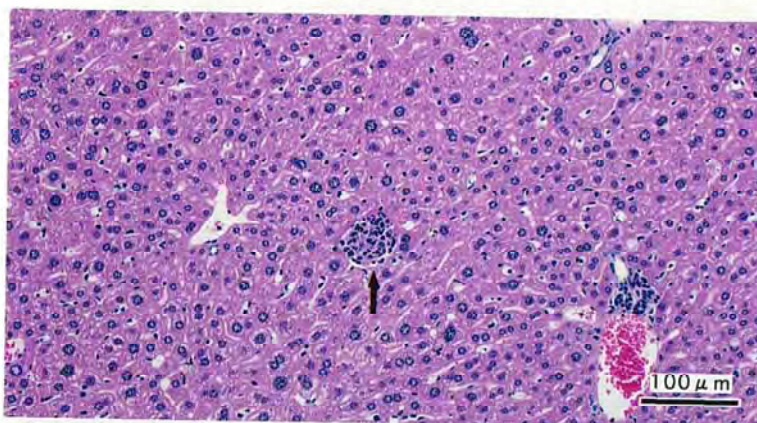

PHOTOGRAPH. 4



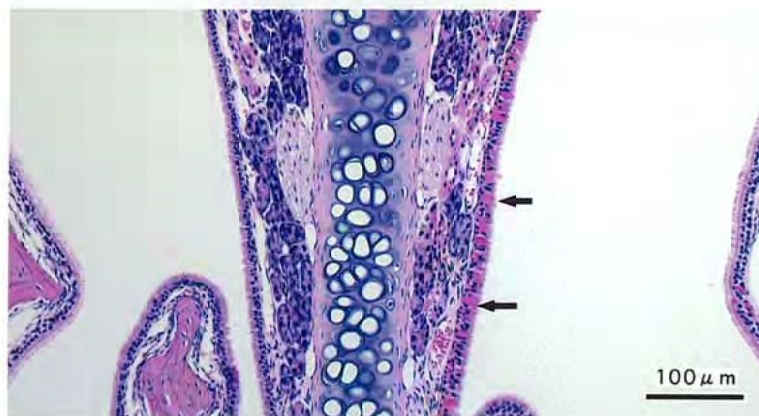

PHOTOGRAPH. 5



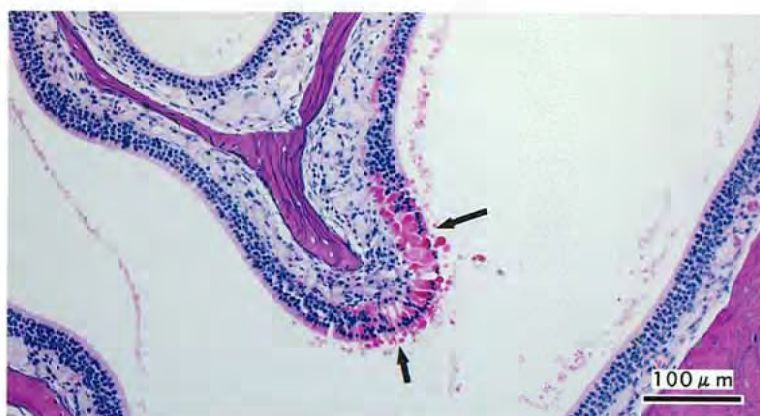

PHOTOGRAPH. 6



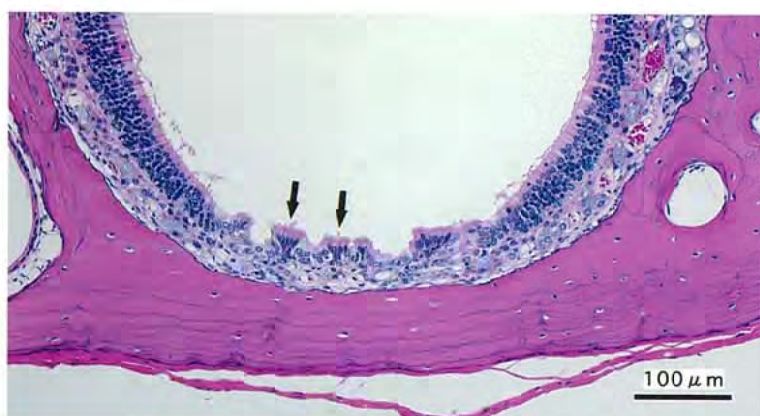

PHOTOGRAPH. 7



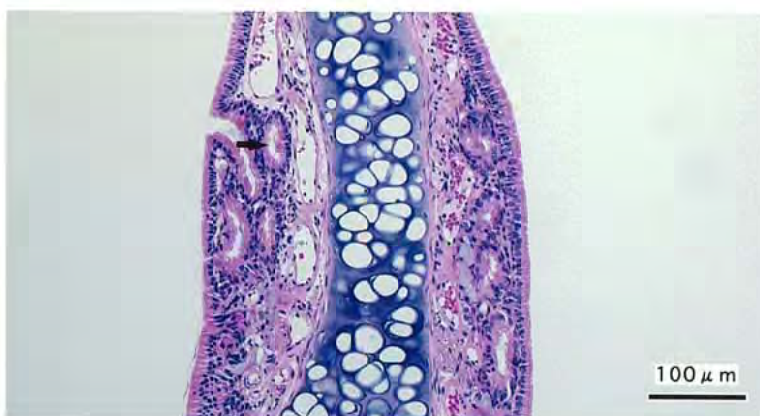

PHOTOGRAPH. 8