

キノリンのラットを用いた経口投与による
がん原性試験（混水試験）報告書

試験番号：0303

PHOTOGRAPHS

PHOTOGRAPHS

- PHOTOGRAPH 1 LEFT: LIVER, RED NODULE (LARGE ARROW)(HEMANGIOSARCOMA)
RIGHT: LUNG, MULTIPLE RED NODULE (SMALL ARROW)
(METASTASIS OF LIVER TUMOR)
RAT, FEMALE, 150ppm, ANIMAL NO. 0303-2117
- PHOTOGRAPH 2 RIGHT: LIVER, RED NODULE (LARGE ARROW)
(HEPATOCELLULAR CARCINOMA)
LEFT: LUNG, MULTIPLE BROWN NODULE (SMALL ARROW)
(METASTASIS OF LIVER TUMOR)
RAT, FEMALE, 600ppm, ANIMAL NO. 0303-2332
- PHOTOGRAPH 3 LIVER: BASOPHILIC CELL FOCUS (ARROW)
RAT, MALE, 200ppm, ANIMAL NO. 0303-1119 (H&E)
- PHOTOGRAPH 4 LIVER: ACIDOPHILIC CELL FOCUS (ARROW)
RAT, MALE, 200ppm, ANIMAL NO. 0303-1149 (H&E)
- PHOTOGRAPH 5 LIVER: HEPATOCELLULAR ADENOMA (ARROW)
RAT, MALE, 800ppm, ANIMAL NO. 0303-1301 (H&E)
- PHOTOGRAPH 6 LIVER: HEPATOCELLULAR CARCINOMA (ARROW)
RAT, MALE, 800ppm, ANIMAL NO. 0303-1301 (H&E)
- PHOTOGRAPH 7 LIVER: HEMANGIOSARCOMA (ARROW)
RAT, MALE, 800ppm, ANIMAL NO. 0303-1340 (H&E)
- PHOTOGRAPH 8 LIVER: HEMANGIOSARCOMA
HIGHER MAGNIFICATION OF PHOTOGRAPH 7
RAT, MALE, 800ppm, ANIMAL NO. 0303-1340 (H&E)
- PHOTOGRAPH 9 LUNG: METASTASIS OF HEMANGIOSARCOMA(ARROW:A) AND
HEPATOCELLULAR CARCINOMA(ARROW:B) FROM THE LIVER
RAT, FEMALE, 600ppm, ANIMAL NO. 0303-2347 (H&E)
- PHOTOGRAPH 10 MESENTERIUM: HEMANGIOMA (ARROW)
RAT, MALE, 800ppm, ANIMAL NO. 0303-1336 (H&E)

PHOTOGRAPHS(CONTINUED)

- PHOTOGRAPH 11 MESENTERIUM: HEMANGIOSARCOMA (ARROW)
RAT, MALE, 800ppm, ANIMAL NO. 0303-1350 (H&E)
- PHOTOGRAPH 12 PERITONEUM: HEMANGIOSARCOMA
RAT, MALE, 800ppm, ANIMAL NO. 0303-1336 (H&E)
- PHOTOGRAPH 13 NASAL CAVITY: ETHESSIONEUROEPITHELIOMA (ARROW)
RAT, MALE, 800ppm, ANIMAL NO. 0303-1301 (H&E)
- PHOTOGRAPH 14 NASAL CAVITY: ETHESSIONEUROEPITHELIOMA
HIGHER MAGNIFICATION OF PHOTOGRAPH 13
RAT, MALE, 800ppm, ANIMAL NO. 0303-1301 (H&E)
- PHOTOGRAPH 15 NASAL CAVITY: SARCOMA NOS (ARROW)
RAT, FEMALE, 300ppm, ANIMAL NO. 0303-2222 (H&E)
- PHOTOGRAPH 16 NASAL CAVITY: SARCOMA NOS,
HIGHER MAGNIFICATION OF PHOTOGRAPH 15
RAT, FEMALE, 300ppm, ANIMAL NO. 0303-2222 (H&E)
- PHOTOGRAPH 17 NASAL CAVITY: BASAL CELL HYPERPLASIA OF THE
OLFACTORY EPITHELIUM (ARROW)
RAT, MALE, 800ppm, ANIMAL NO. 0303-1329 (H&E)
- PHOTOGRAPH 18 NASAL CAVITY: ATYPICAL HYPERPLASIA OF THE
OLFACTORY GLAND (ARROW)
RAT, FEMALE, 600ppm, ANIMAL NO. 0303-2309 (H&E)



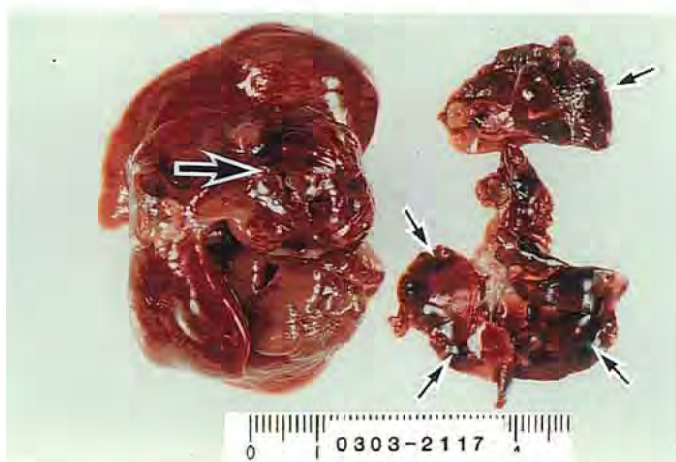

PHOTOGRAPH 1



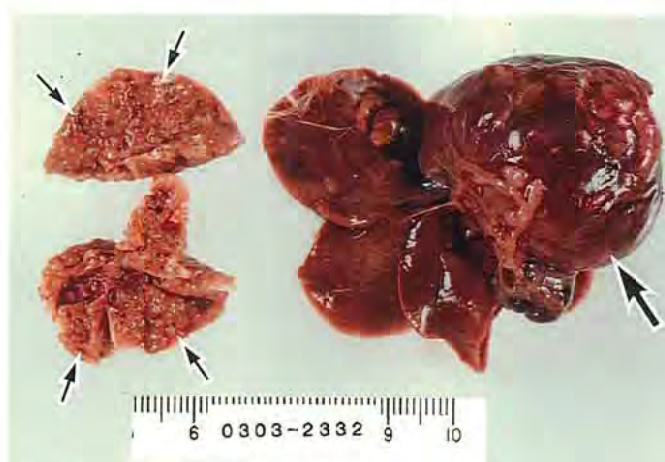

PHOTOGRAPH 2



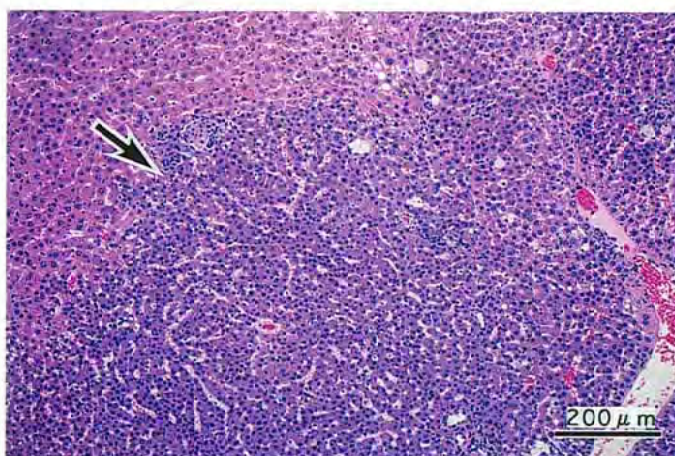

PHOTOGRAPH 3



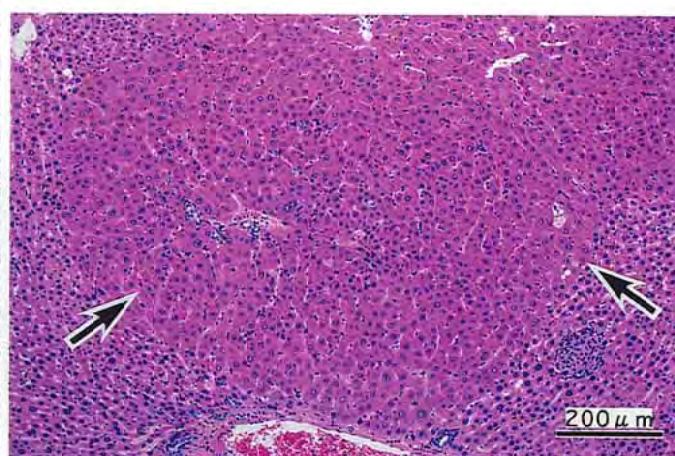

PHOTOGRAPH 4



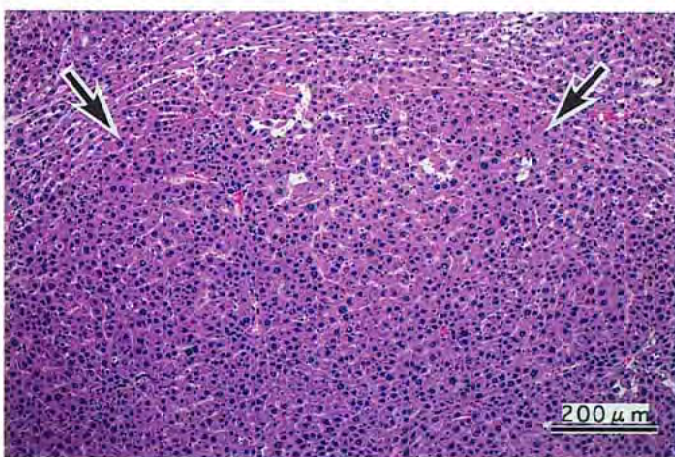

PHOTOGRAPH 5



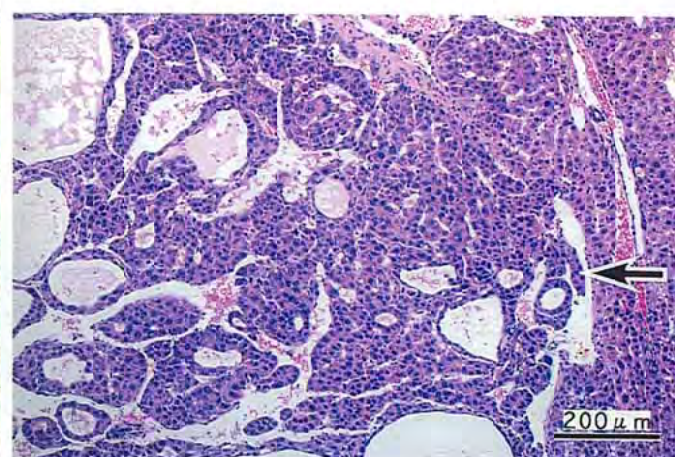

PHOTOGRAPH 6



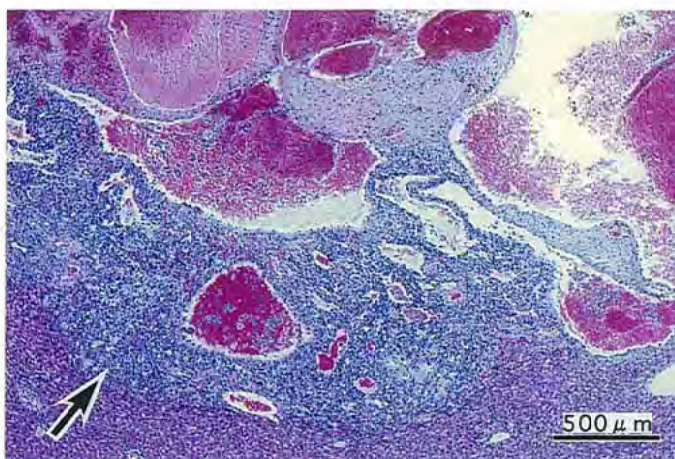

PHOTOGRAPH 7



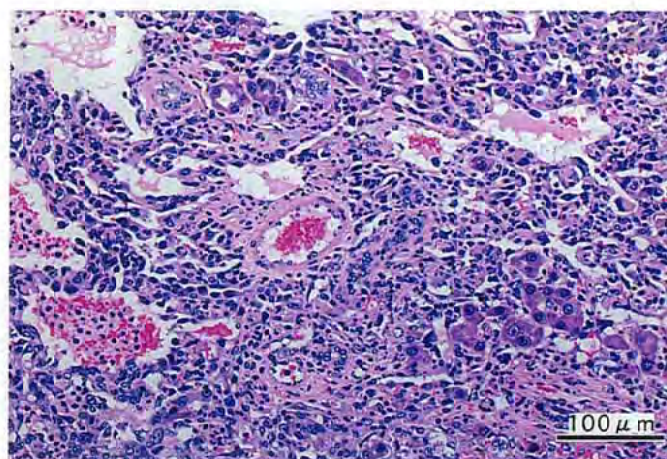

PHOTOGRAPH 8



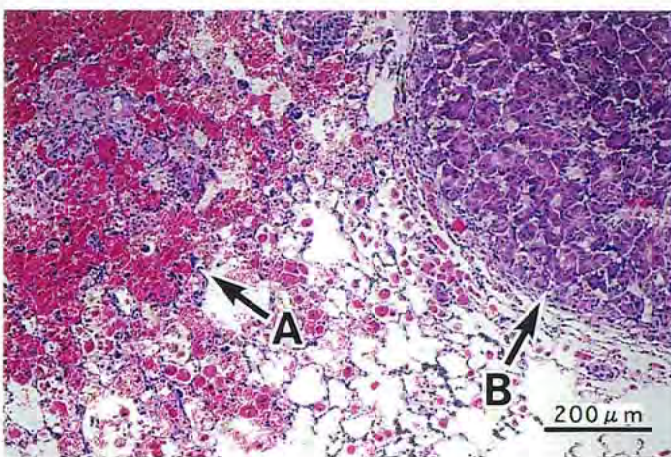

PHOTOGRAPH 9



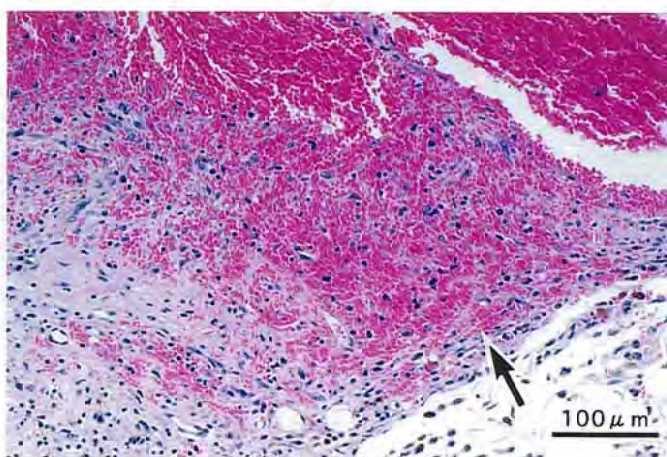

PHOTOGRAPH 10



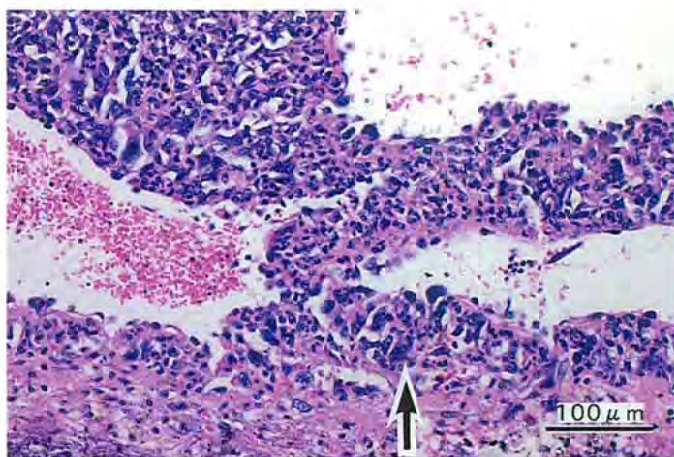

PHOTOGRAPH 11



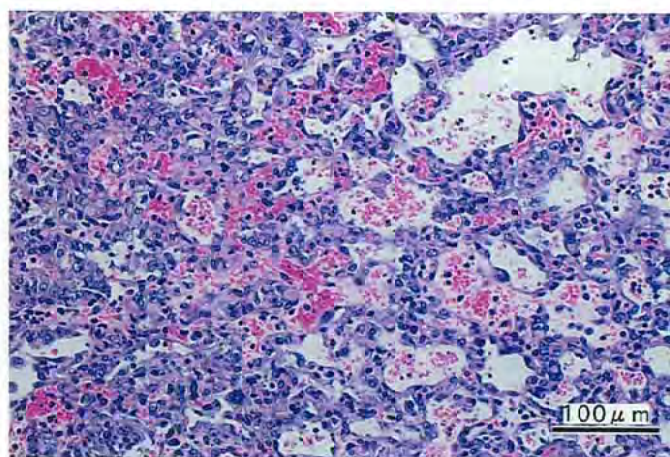

PHOTOGRAPH 12



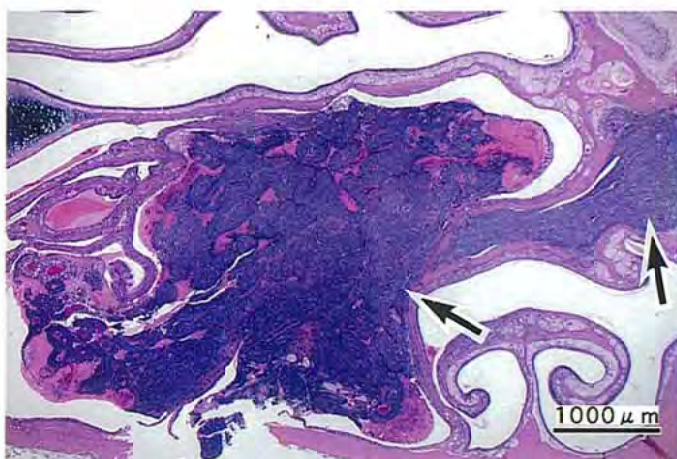

PHOTOGRAPH 13



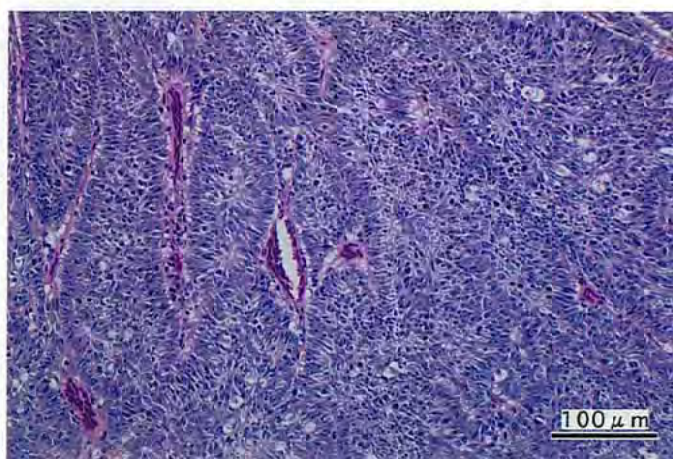

PHOTOGRAPH 14



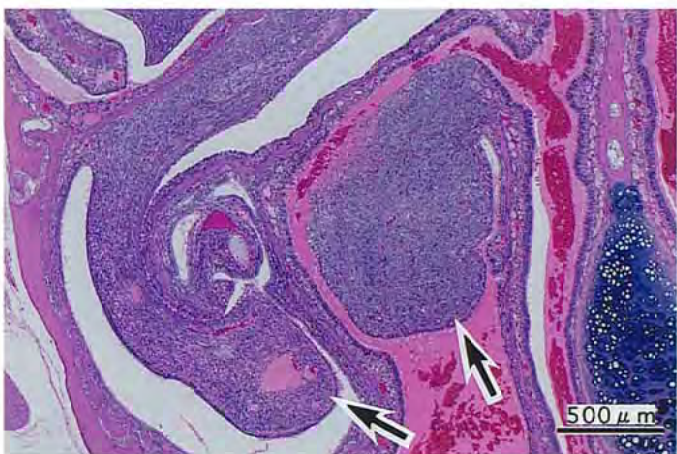

PHOTOGRAPH 15



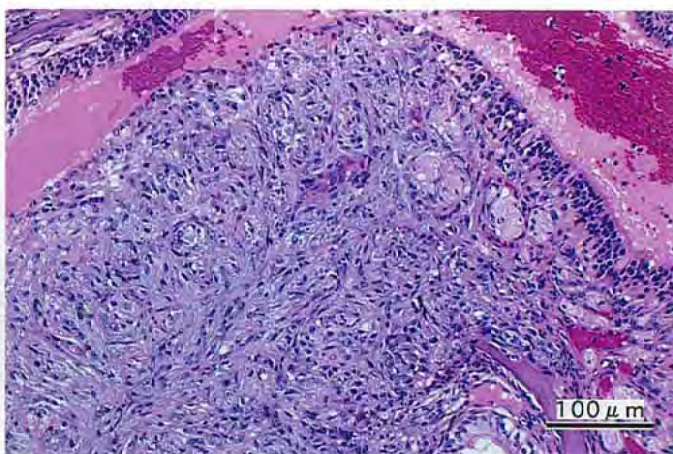

PHOTOGRAPH 16



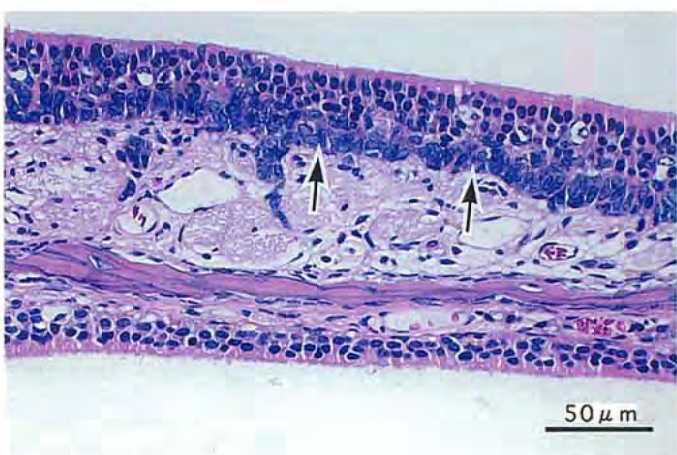

PHOTOGRAPH 17



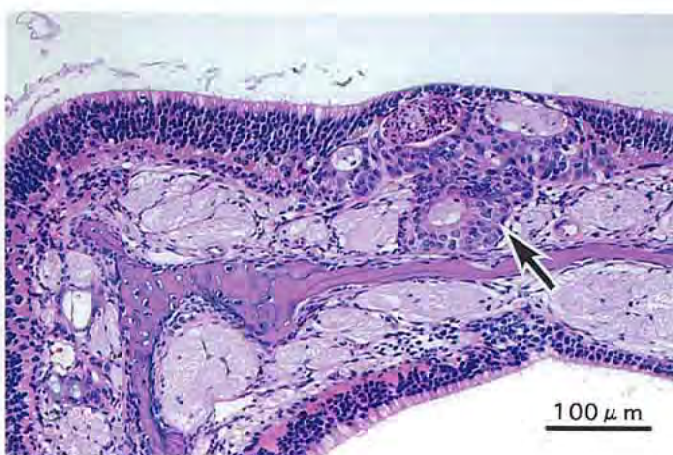

PHOTOGRAPH 18