ブチル 2,3-エポキシプロピル エーテルのラット
を用いた吸入によるがん原性試験報告書

試験番号 : 0437

PHOTOGRAPHS



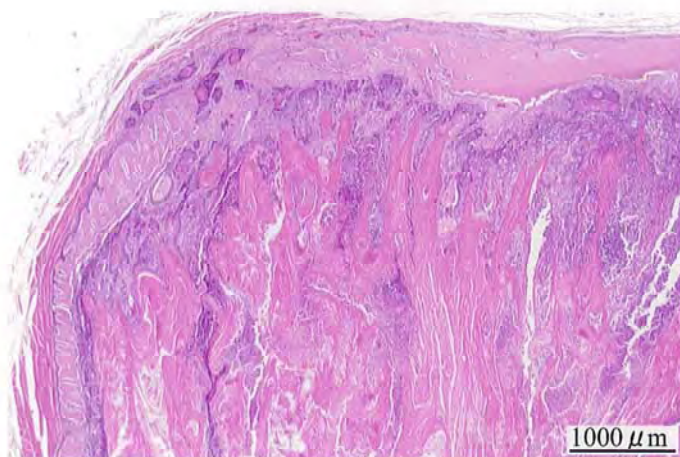

Photograph 1
Nasal cavity: Squamous cell carcinoma
Rat, Male, 90 ppm, Animal No. 0437-1322 (H&E)



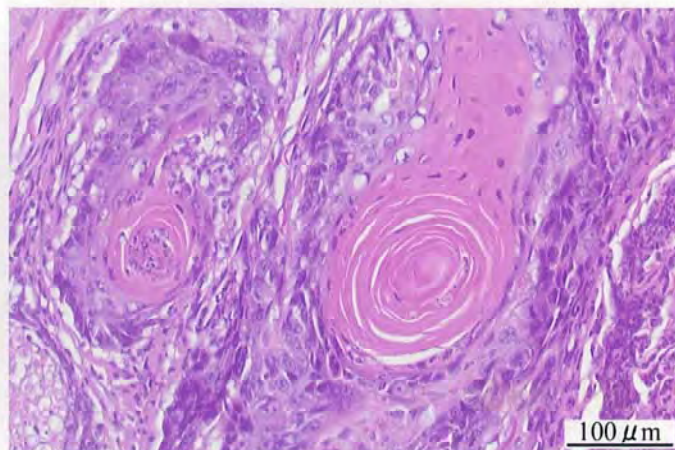

Photograph 2
Nasal cavity: Squamous cell carcinoma
Higher magnification of photograph 1.
Rat, Male, 90 ppm, Animal No. 0437-1322 (H&E)



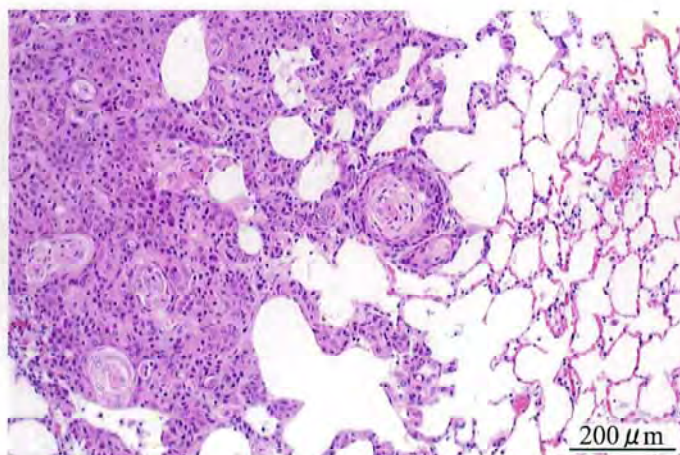

Photograph 3
Lung: Metastasis of nasal cavity tumor
(squamous cell carcinoma)
Rat, Male, 90 ppm, Animal No. 0437-1301 (H&E)



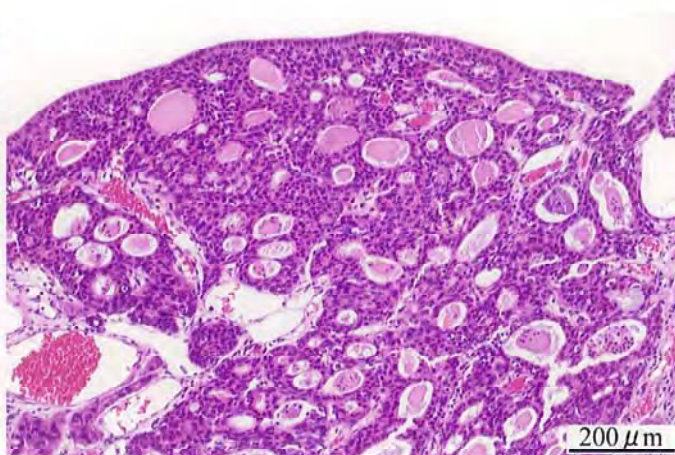

Photograph 4
Nasal cavity: Adenoma
Rat, Male, 30 ppm, Animal No. 0437-1210 (H&E)



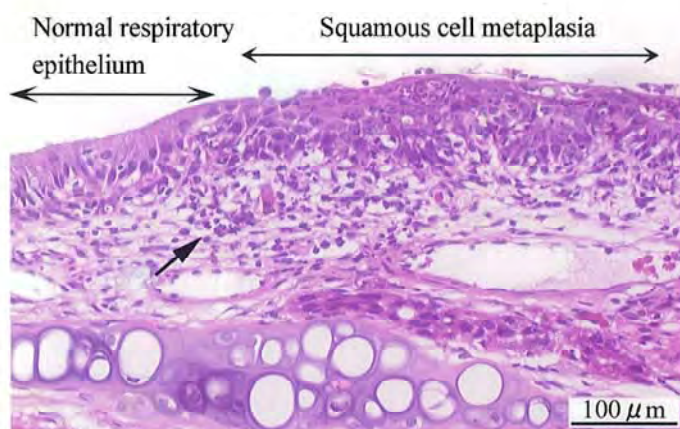

Photograph 5
Nasal cavity (respiratory epithelium): Squamous cell
metaplasia and inflammation (Arrow)
Rat, Male, 90 ppm, Animal No. 0437-1336 (H&E)



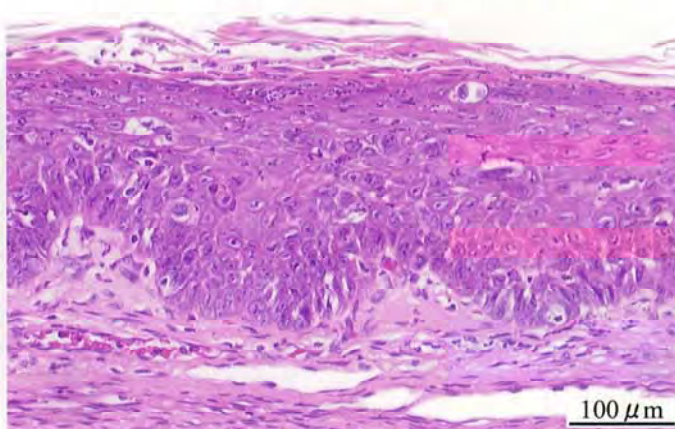

Photograph 6
Nasal cavity (respiratory epithelium): Squamous cell metaplasia
with hyperplasia
Rat, Male, 90 ppm, Animal No. 0437-1307 (H&E)



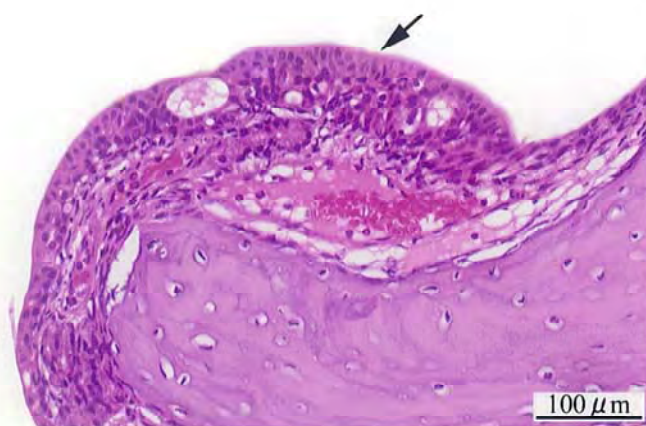

Photograph 7
Nasal cavity (transitional epithelium): Hyperplasia (Arrow)
Rat, Male, 30 ppm, Animal No. 0437-1246 (H&E)



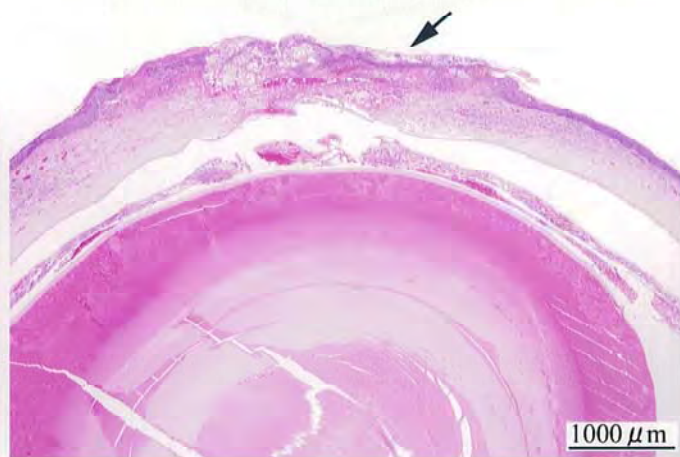

Photograph 8
Eye: Keratitis (Arrow)
Rat, Male, 90 ppm, Animal No. 0437-1343 (H&E)