

β -クロロプロピオン酸のラット及びマウスを用いた
経口投与によるがん原性予備試験(混水試験)報告書

試験番号

2 週 間 : ラット/0093 ; マウス/0094

1 3 週 間 : ラット/0107 ; マウス/0108

PHOTOGRAPHS

P H O T O G R A P H S

PHOTOGRAPH 1 NASAL CAVITY,NORMAL:RESPIRATORY EPITHELIUM,(↑)
13-WEEK STUDY,MOUSE,FEMALE,CONTROL,ANIMAL No.0108-2003
(H&E, × 300)

PHOTOGRAPH 2 NASAL CAVITY,EOSINOPHILIC CHANGE:RESPIRATORY EPITHELIUM,(↑)
13-WEEK STUDY,MOUSE,FEMALE,8000ppm,ANIMAL No.0108-2502
(H&E, × 300)

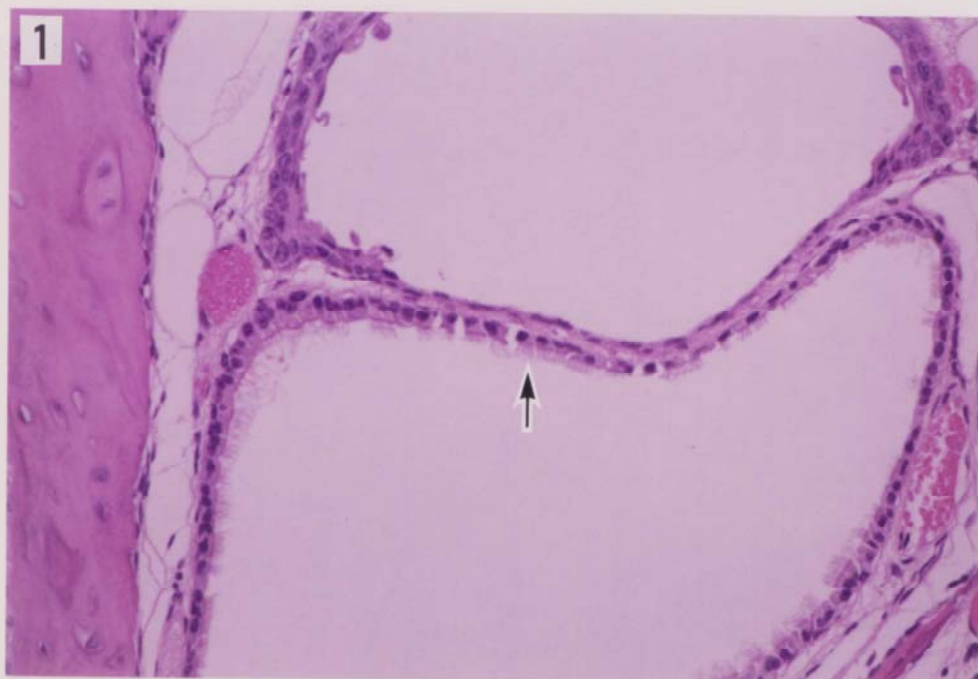

PHOTOGRAPH 1

NASAL CAVITY, NORMAL : RESPIRATORY EPITHELIUM,(↑)

13-WEEK STUDY, MOUSE, FEMALE ,CONTROL, ANIMAL No.0108-2003

(H&E, × 300)



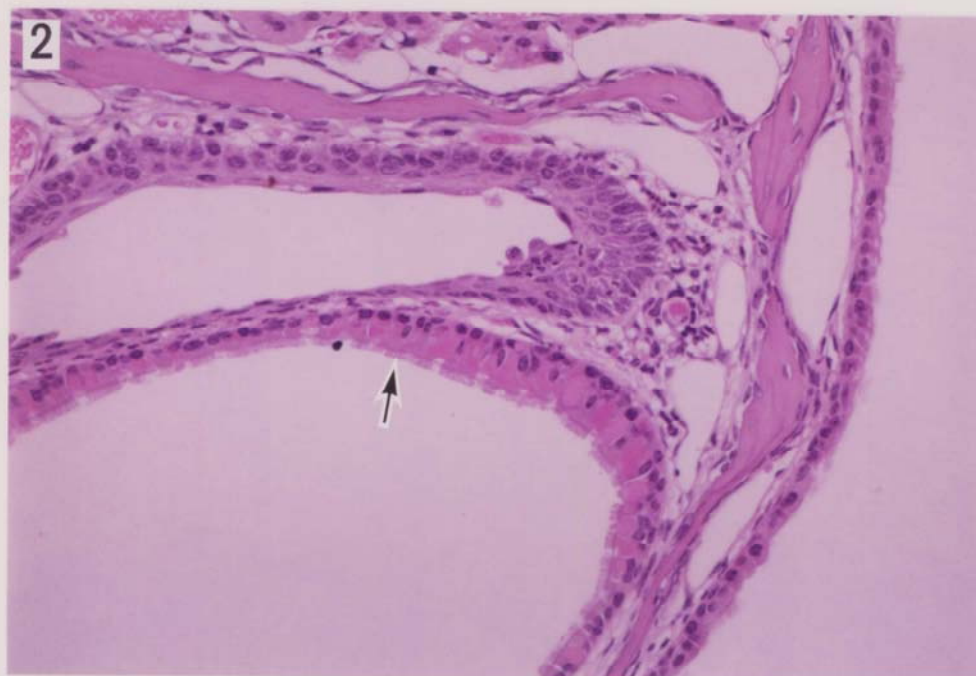

PHOTOGRAPH 2

NASAL CAVITY, EOSINOPHILIC CHANGE : RESPIRATORY EPITHELIUM,(↑)

13-WEEK STUDY, MOUSE, FEMALE, 8000ppm, ANIMAL No.0108-2502

(H&E, × 300)